



KK OPG & DENTAL X-RAYS

Opp. G. G. Hospital, Murinjapalam,
Medical College P.O. Thiruvananthapuram
Ph: +919037753718

MATHEWKUTTY PC 71/M

4-10-23

CBCT – REPORT

Patient name	MATHEWKUTTY PC					Study Date	3-10-23
Op No.	123576	Age	71	Sex	M	Report Date	4-10-23
Ref. Doctor	DR CP JOHN					Study Purpose	General assessment
Clinical Notes/ Provisional Diagnosis	Full mouth evaluation						

CBCT scan of taken using Newtom Giano.

*Detailed report on last page

PANORAMIC VIEW





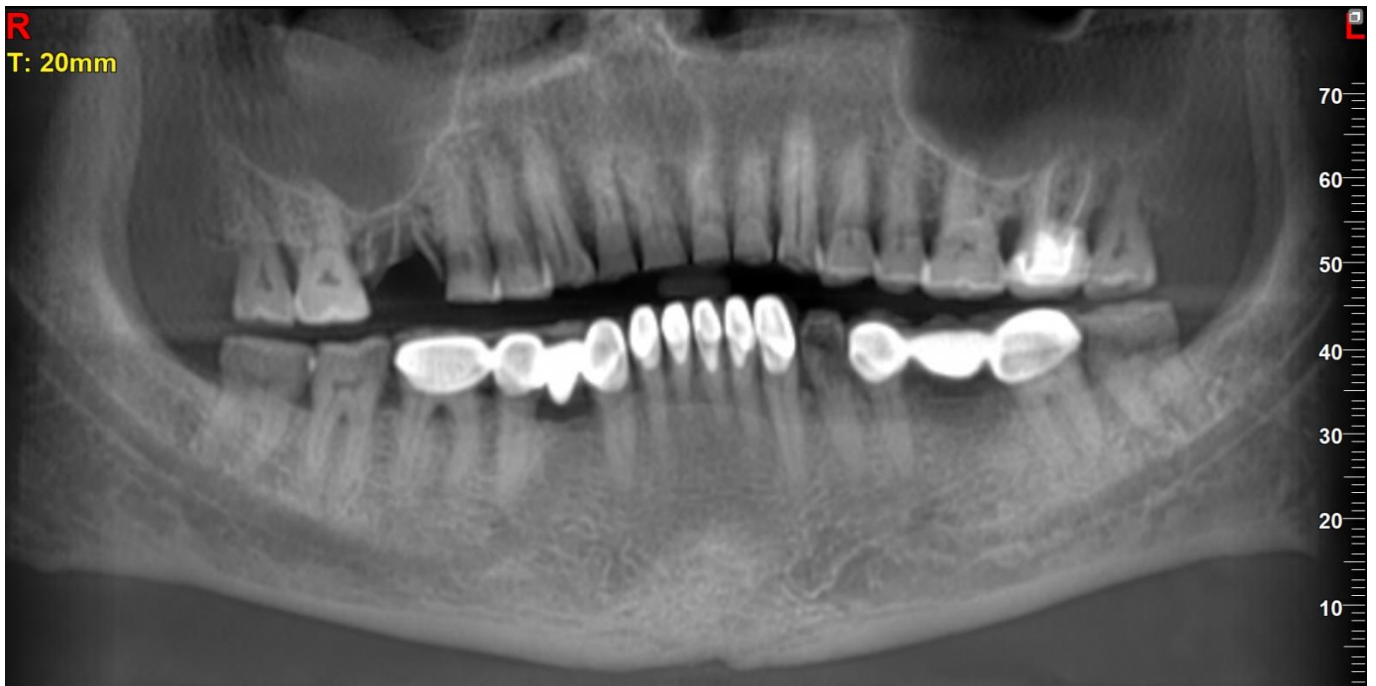

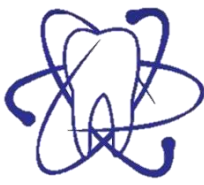

KK OPG & DENTAL X-RAYS

Opp. G. G. Hospital, Murinjapalam,
Medical College P.O. Thiruvananthapuram
Ph: +919037753718

MATHEWKUTTY PC 71/M

4-10-23

3D OVERVIEW

D1



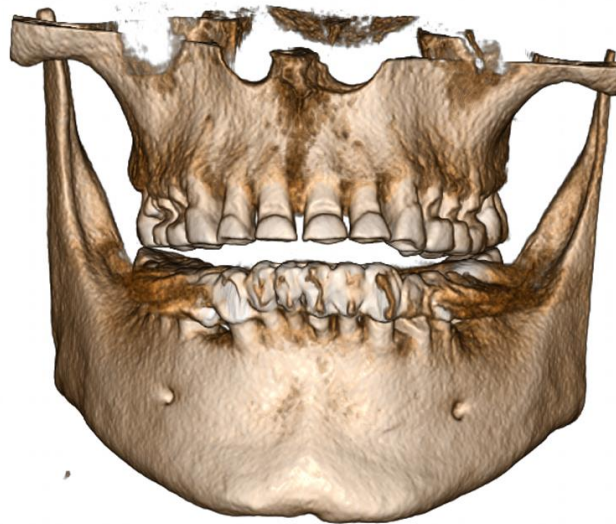

3D Img



D3



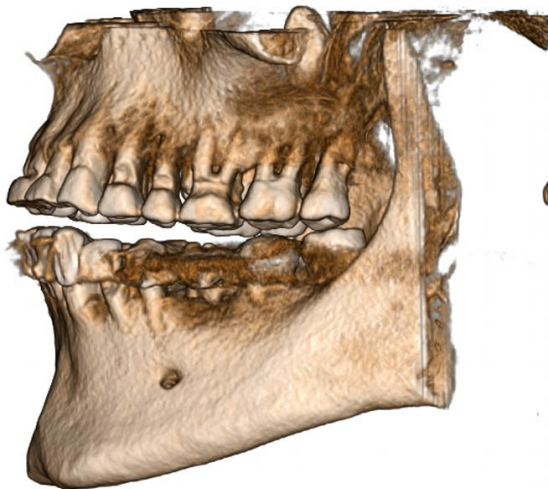

3D Img



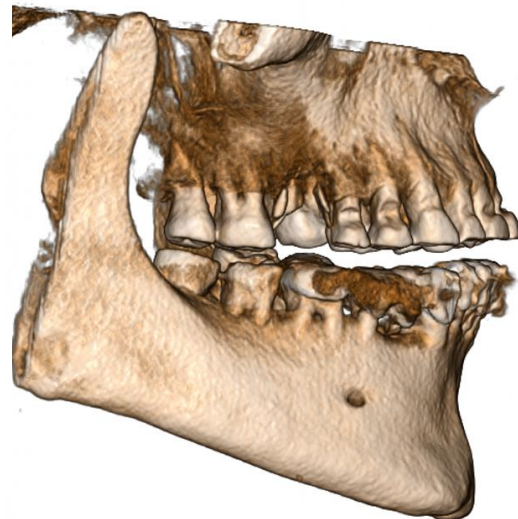

3D Img





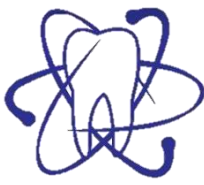

KK OPG & DENTAL X-RAYS

Opp. G. G. Hospital, Murinjapalam,
Medical College P.O. Thiruvananthapuram
Ph: +919037753718

MATHEWKUTTY PC 71/M

4-10-23

AXIAL SECTIONS



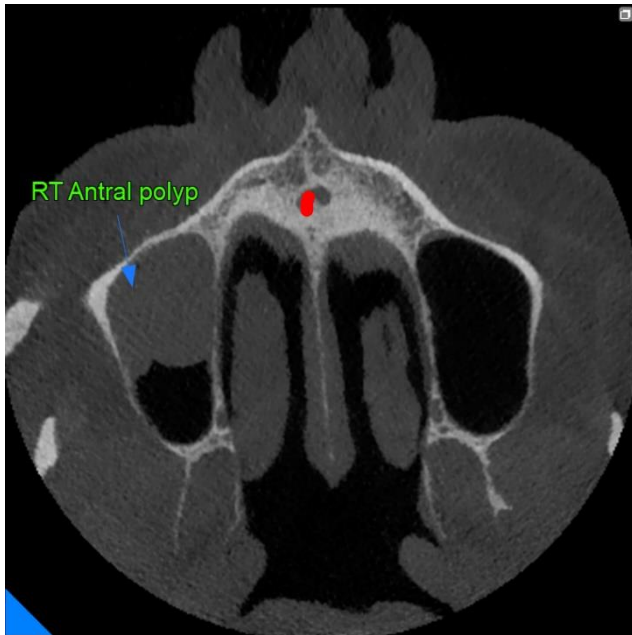

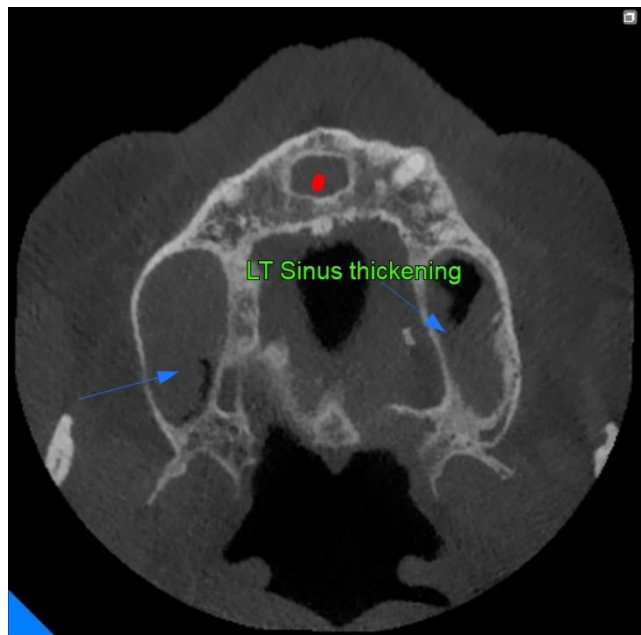

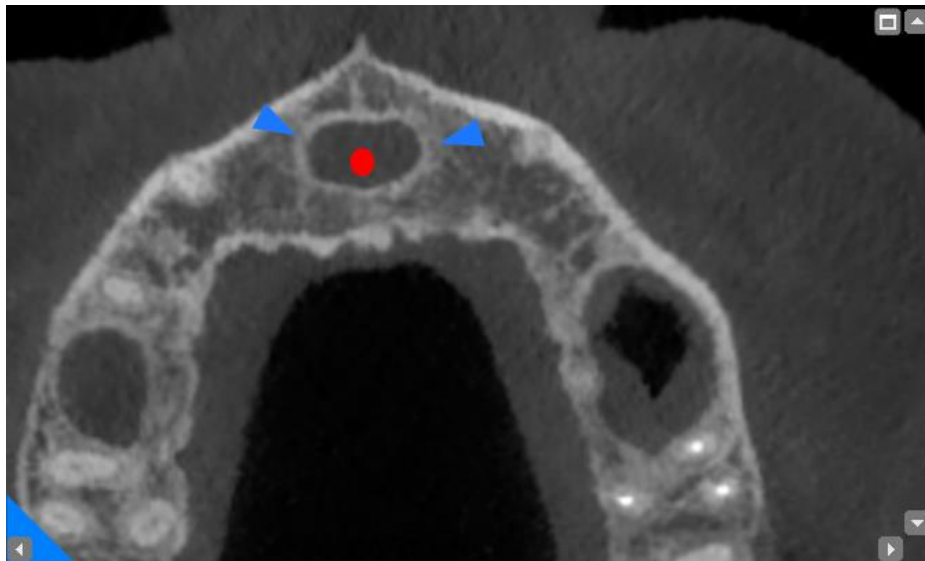

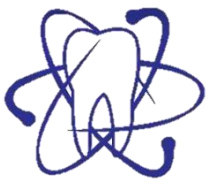

KK OPG & DENTAL X-RAYS

Opp. G. G. Hospital, Murinjapalam,
Medical College P.O. Thiruvananthapuram
Ph: +919037753718

MATHEWKUTTY PC 71/M

4-10-23



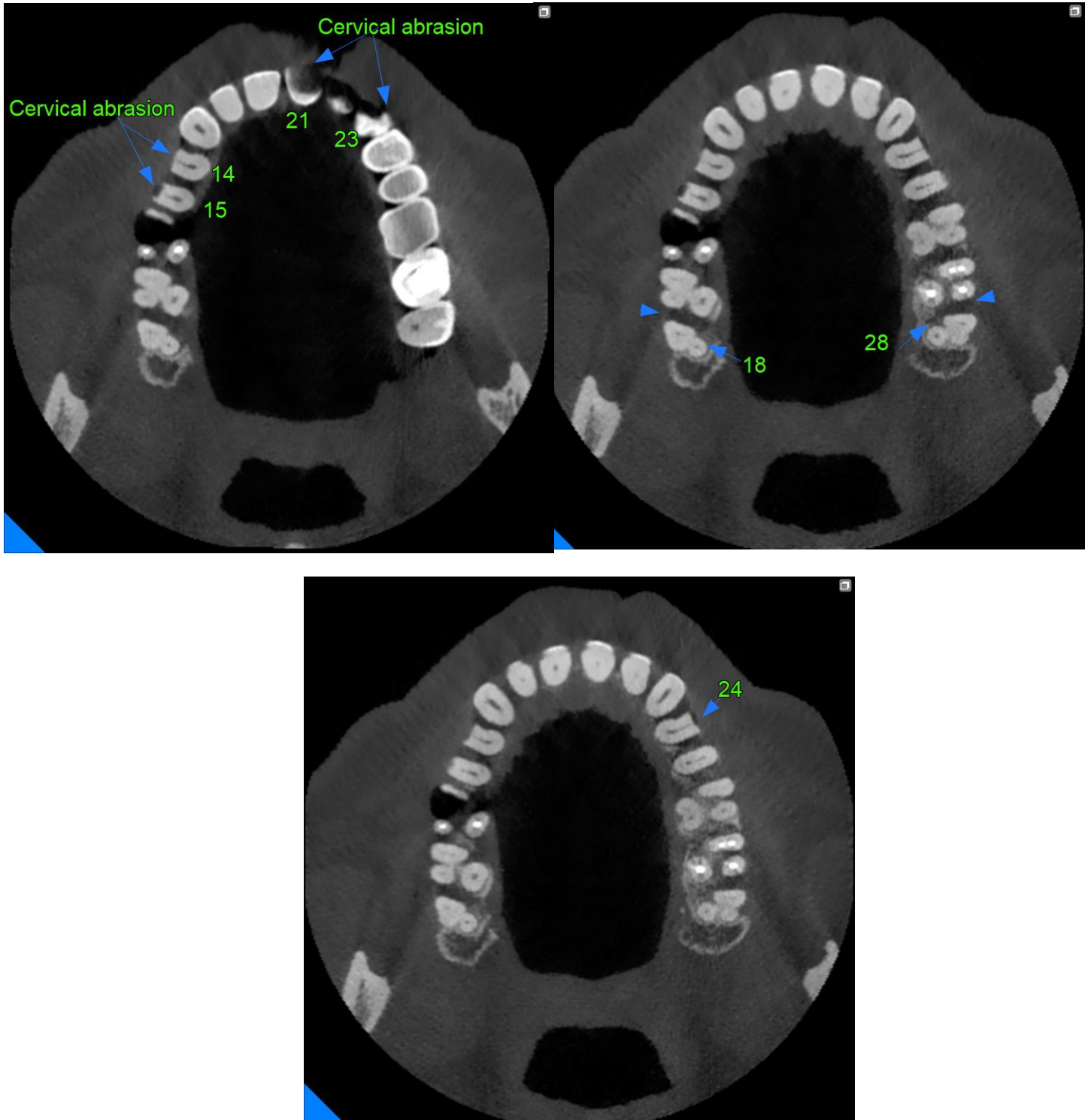

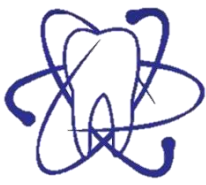

KK OPG & DENTAL X-RAYS

Opp. G. G. Hospital, Murinjapalam,
Medical College P.O. Thiruvananthapuram
Ph: +919037753718

MATHEWKUTTY PC 71/M

4-10-23





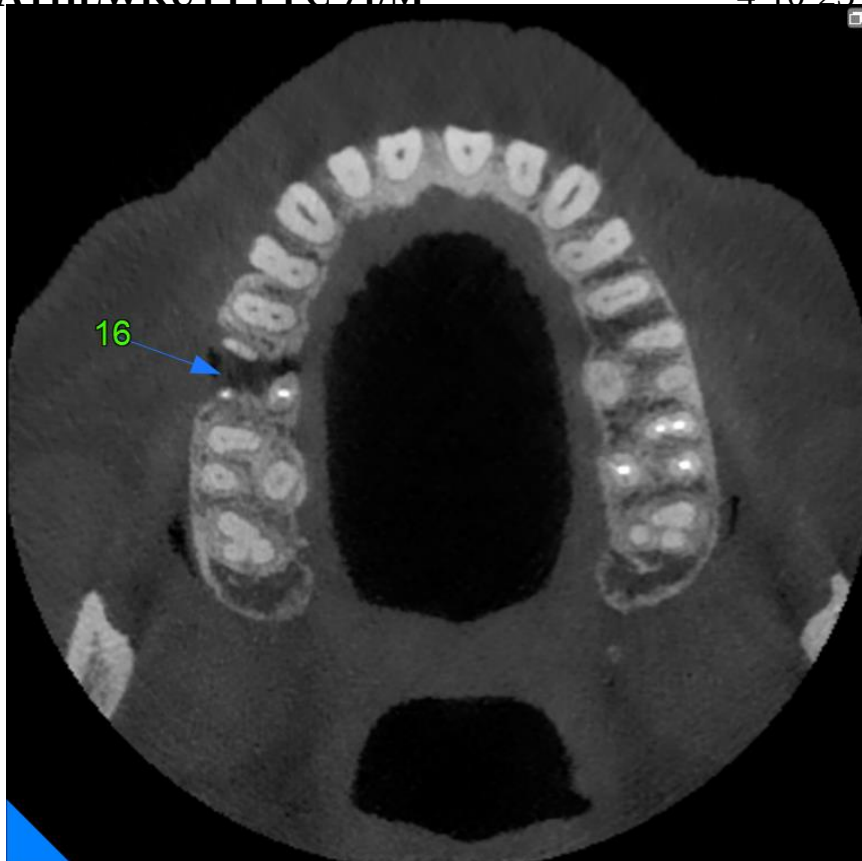

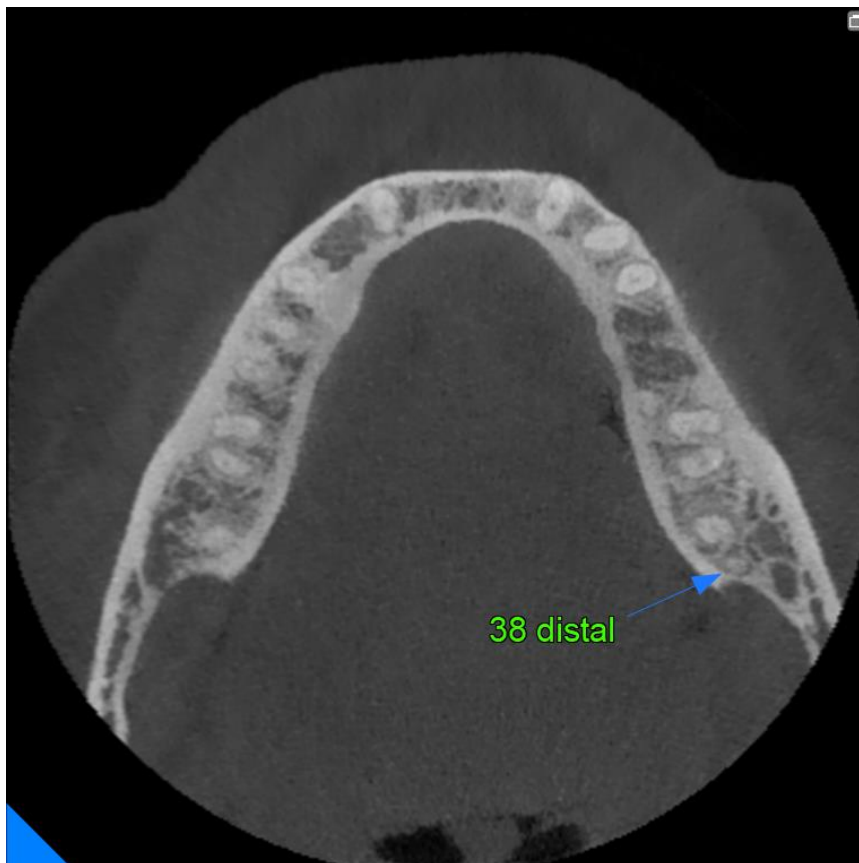

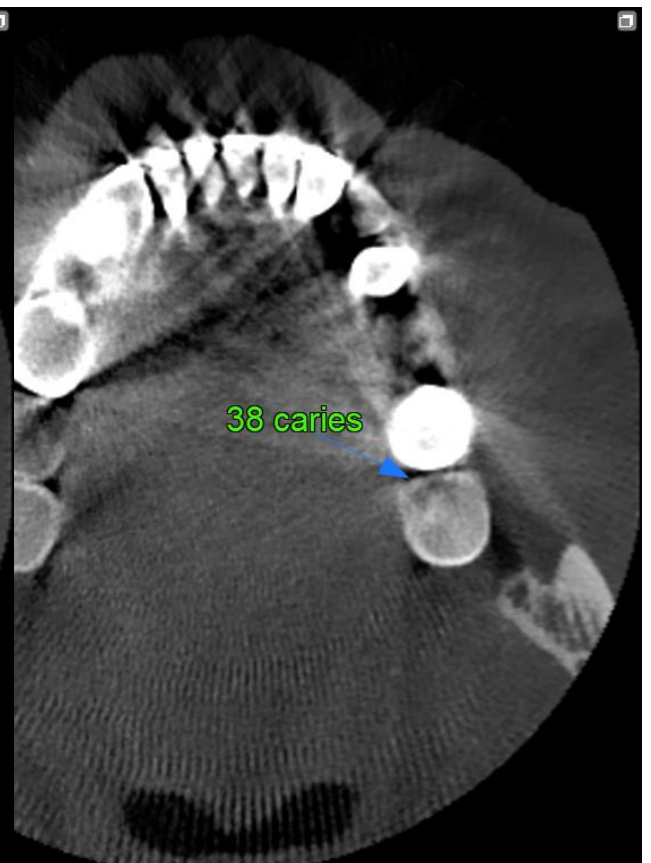

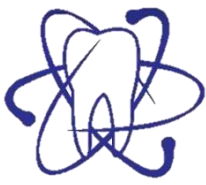

KK OPG & DENTAL X-RAYS

Opp. G. G. Hospital, Murinjapalam,
Medical College P.O. Thiruvananthapuram
Ph: +919037753718

MATHEWKUTTY PC 71/M

4-10-23

CORONAL SECTIONS



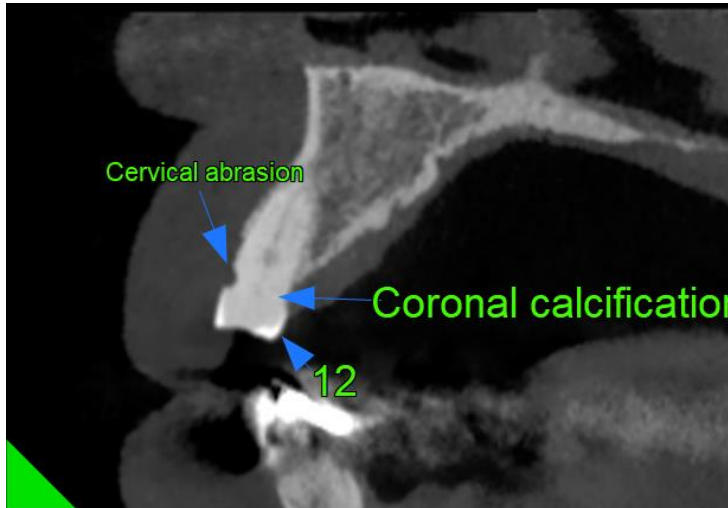

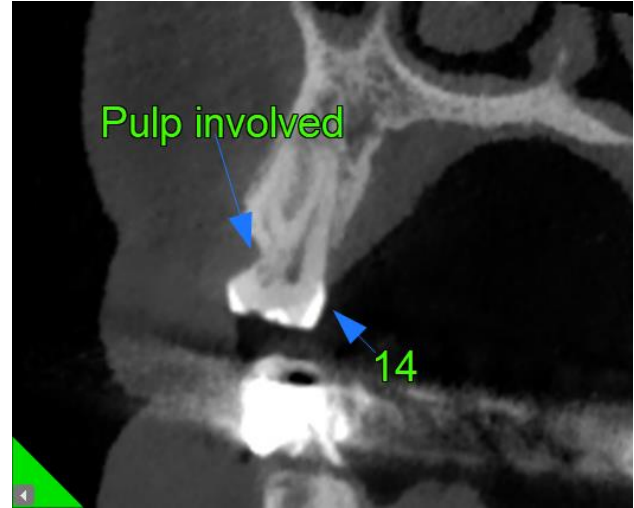

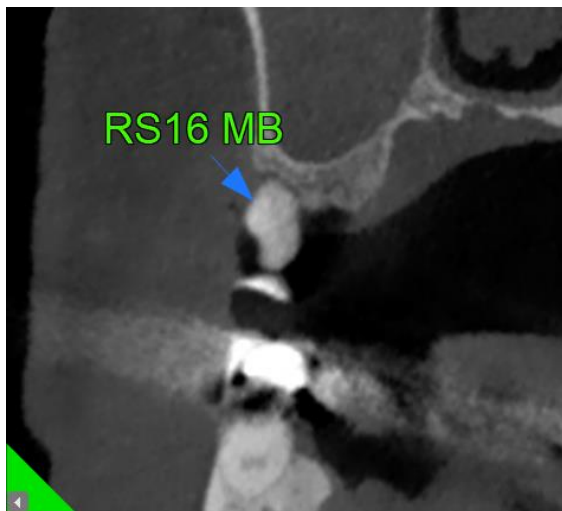

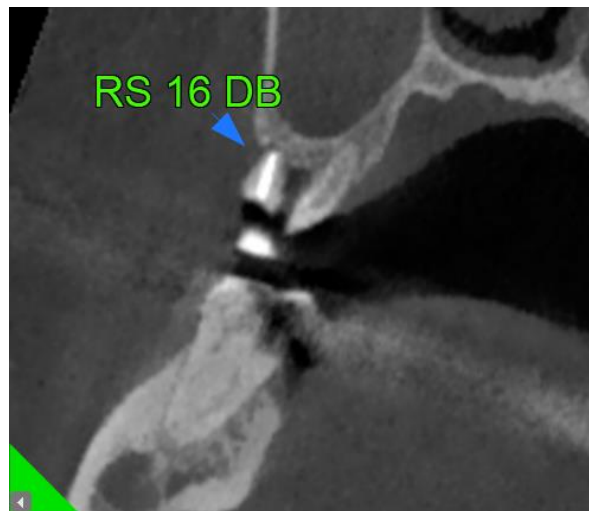

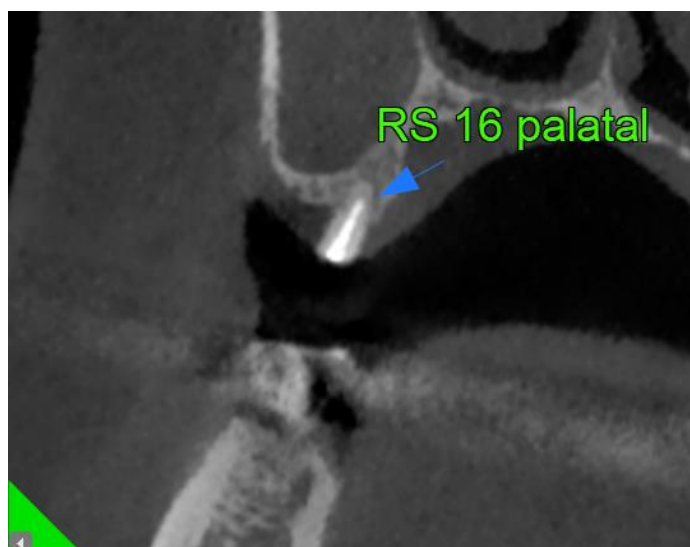

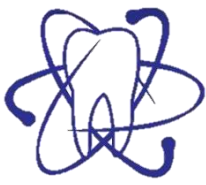

KK OPG & DENTAL X-RAYS

Opp. G. G. Hospital, Murinjapalam,
Medical College P.O. Thiruvananthapuram
Ph: +919037753718

MATHEWKUTTY PC 71/M

4-10-23



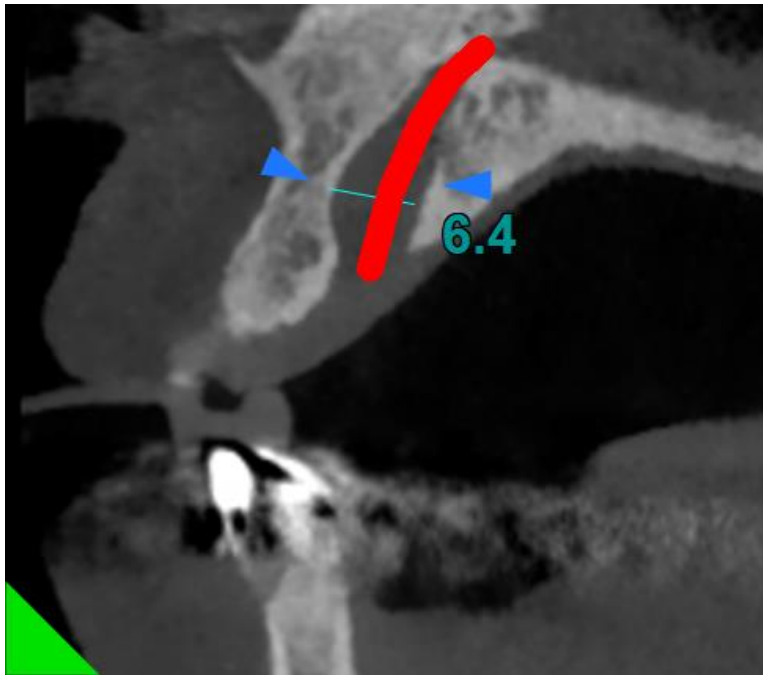

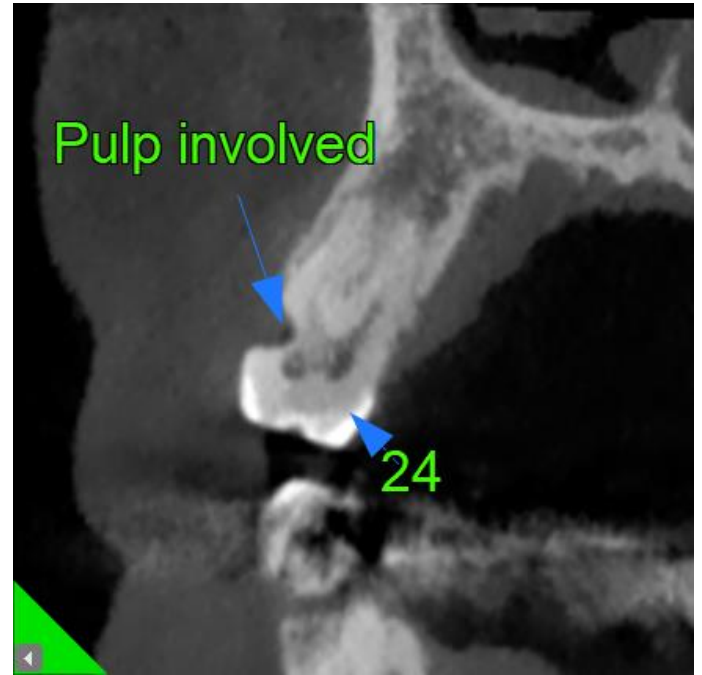

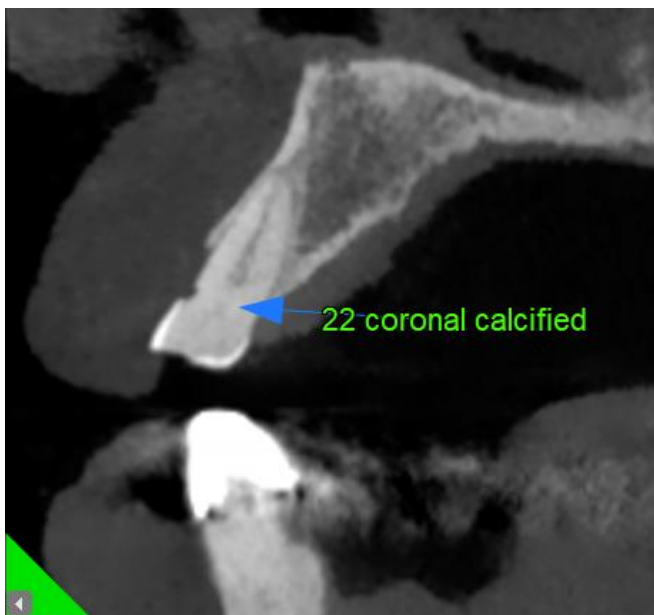

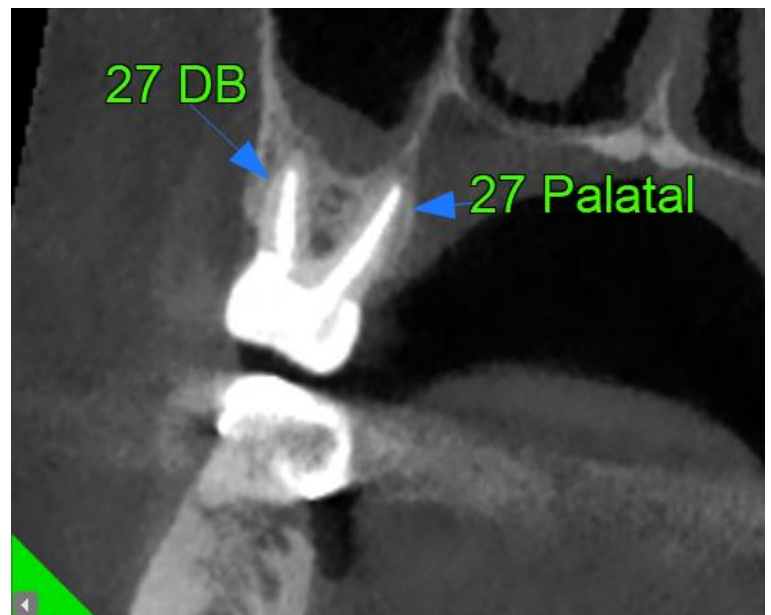

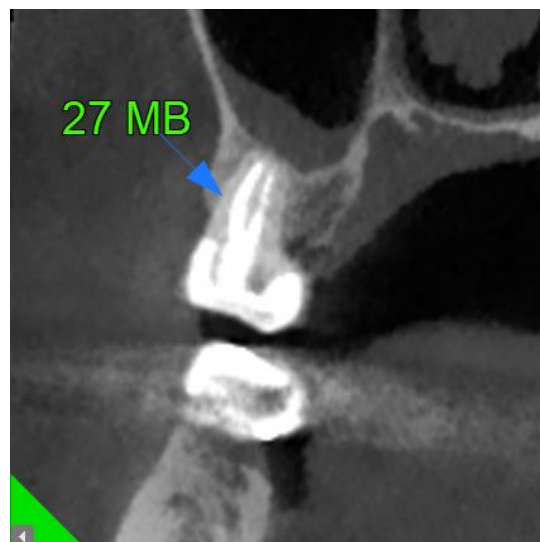

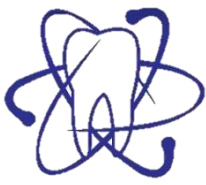

KK OPG & DENTAL X-RAYS

Opp. G. G. Hospital, Murinjapalam,
Medical College P.O. Thiruvananthapuram
Ph: +919037753718

MATHEWKUTTY PC 71/M

4-10-23





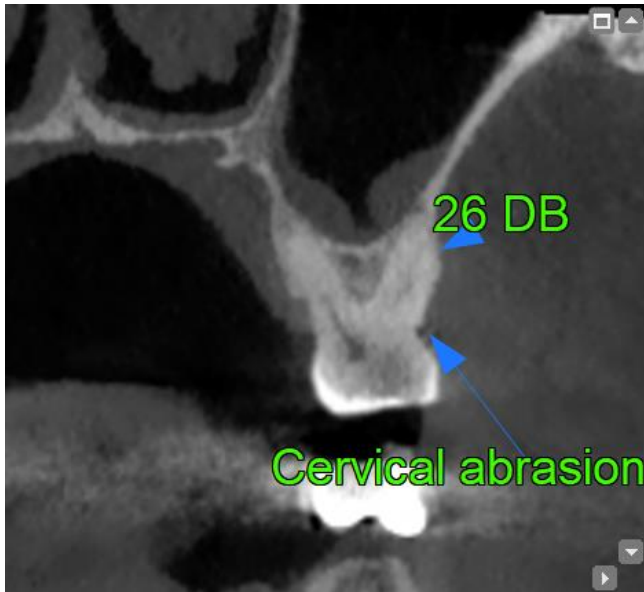

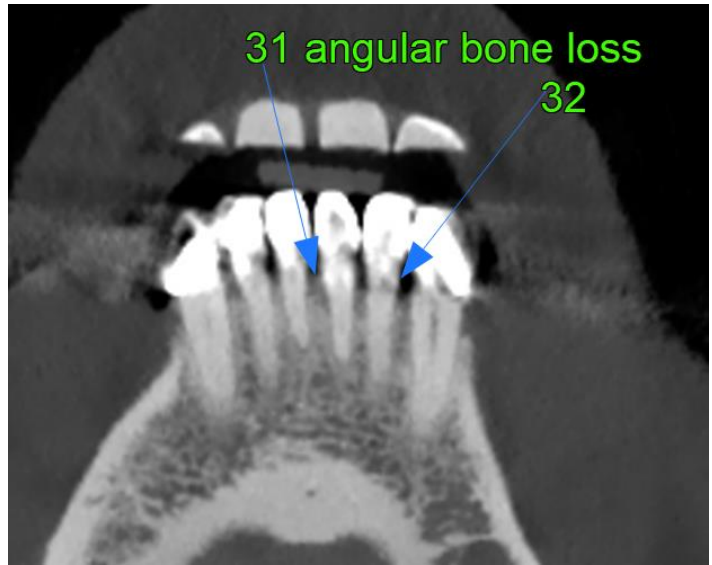

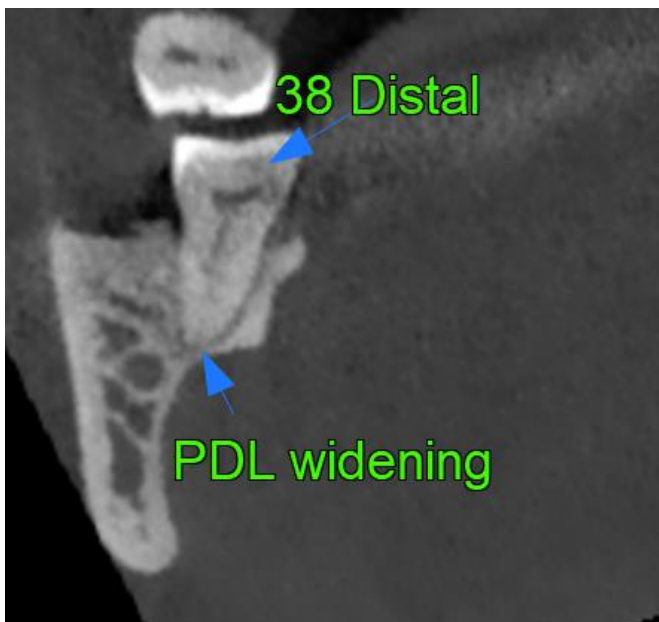

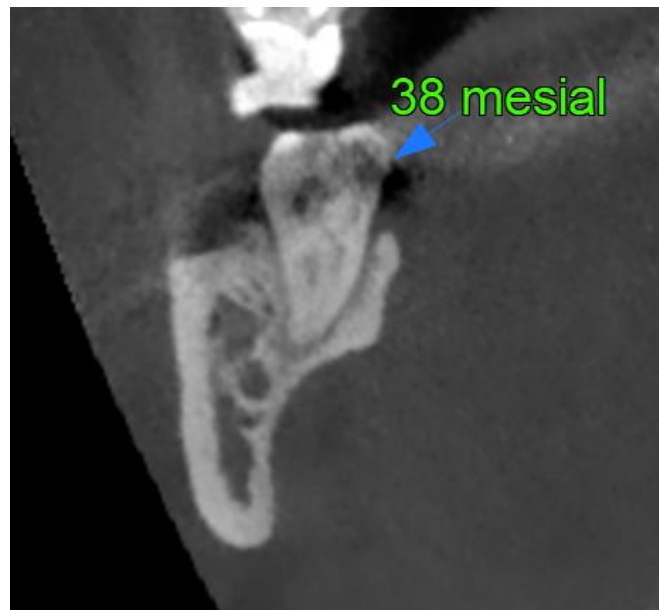

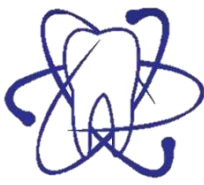

KK OPG & DENTAL X-RAYS

Opp. G. G. Hospital, Murinjapalam,
Medical College P.O. Thiruvananthapuram
Ph: +919037753718

MATHEWKUTTY PC 71/M

4-10-23

SAGITTAL SECTIONS



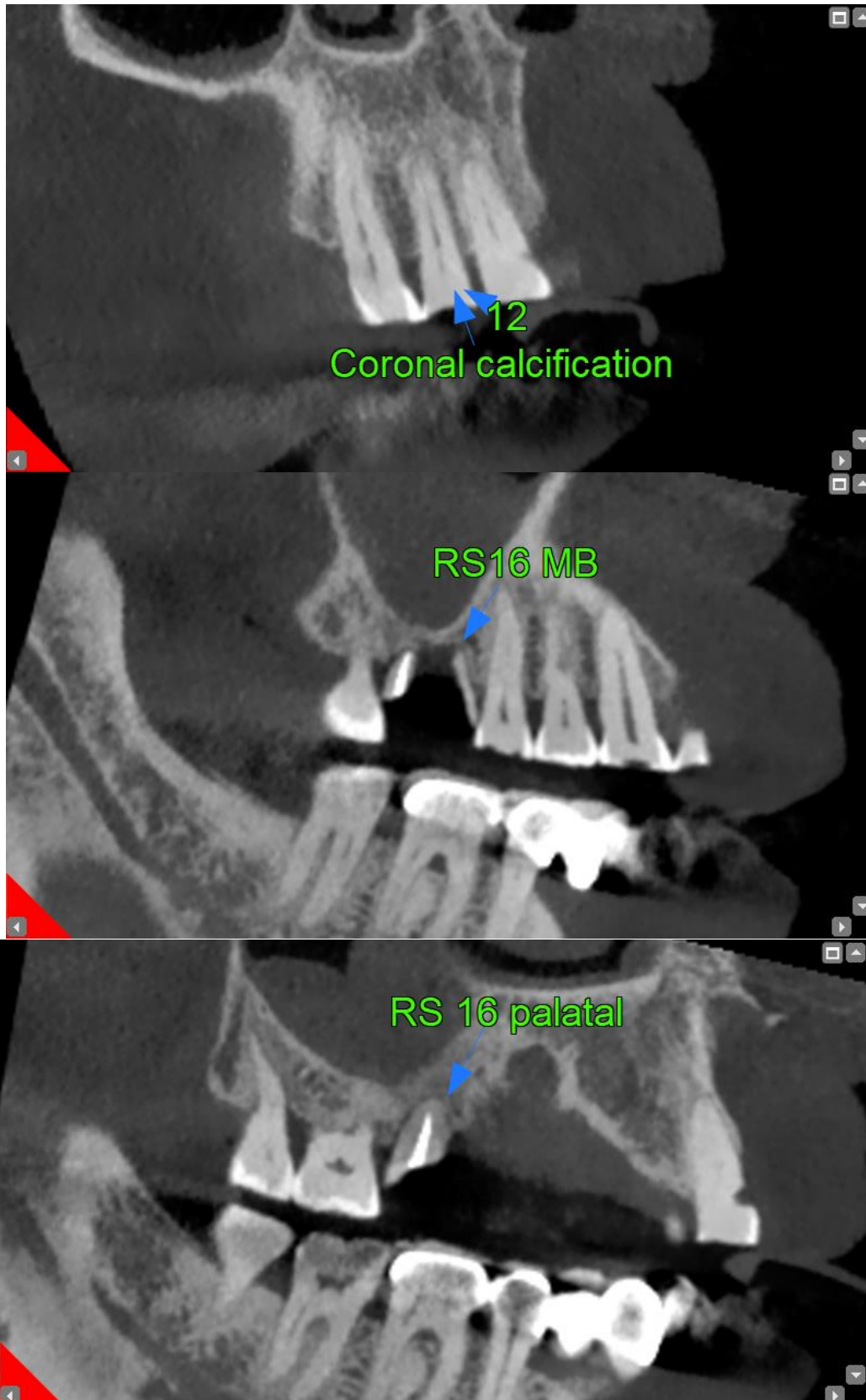

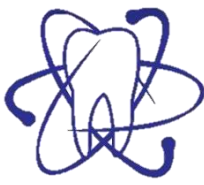

KK OPG & DENTAL X-RAYS

Opp. G. G. Hospital, Murinjapalam,
Medical College P.O. Thiruvananthapuram
Ph: +919037753718

MATHEWKUTTY PC 71/M

4-10-23



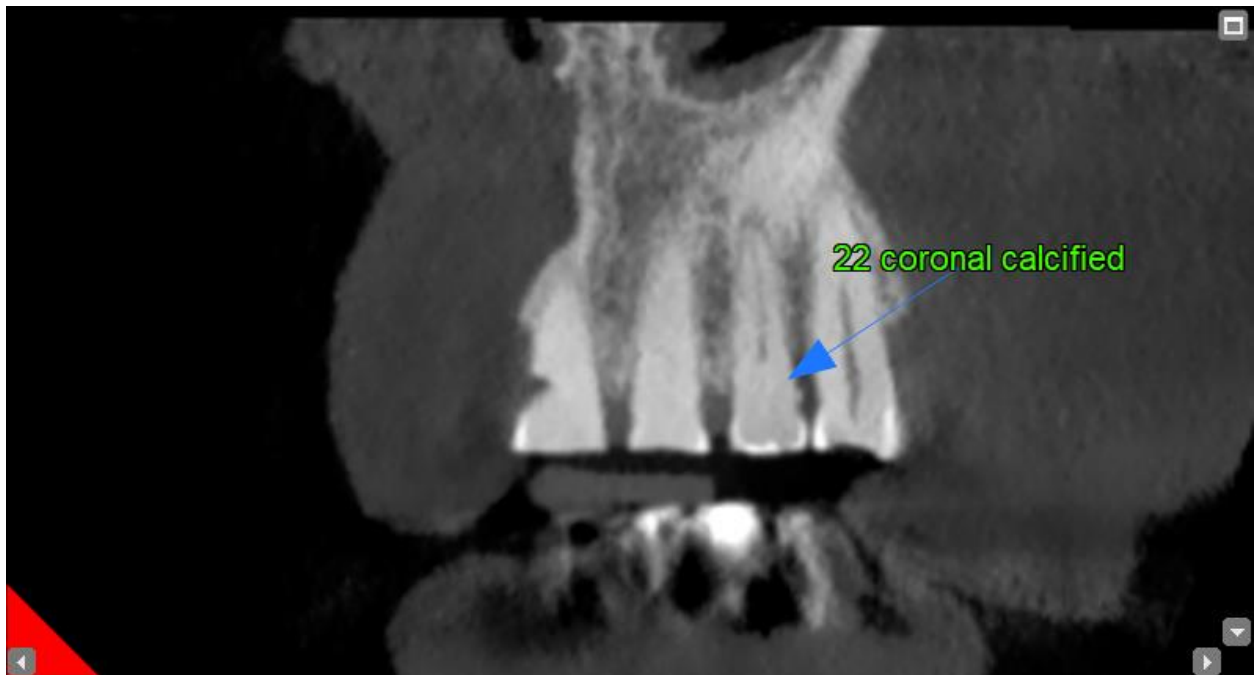

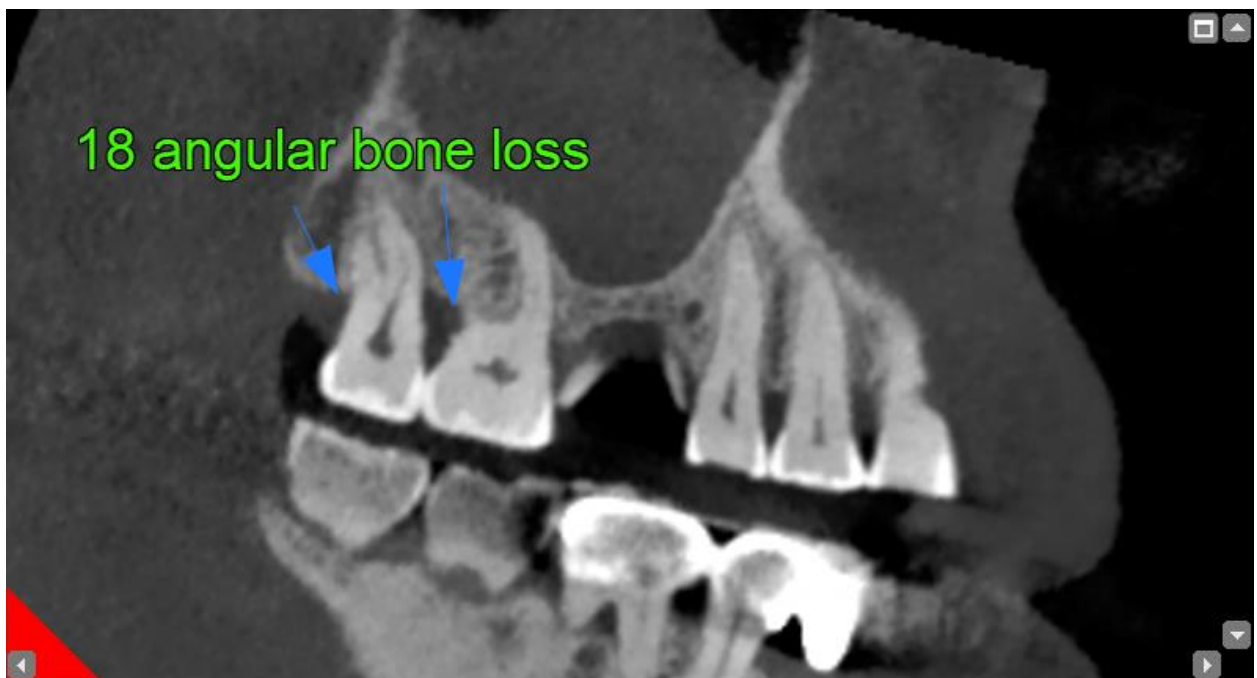

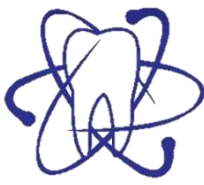

KK OPG & DENTAL X-RAYS

Opp. G. G. Hospital, Murinjapalam,
Medical College P.O. Thiruvananthapuram
Ph: +919037753718

MATHEWKUTTY PC 71/M

4-10-23



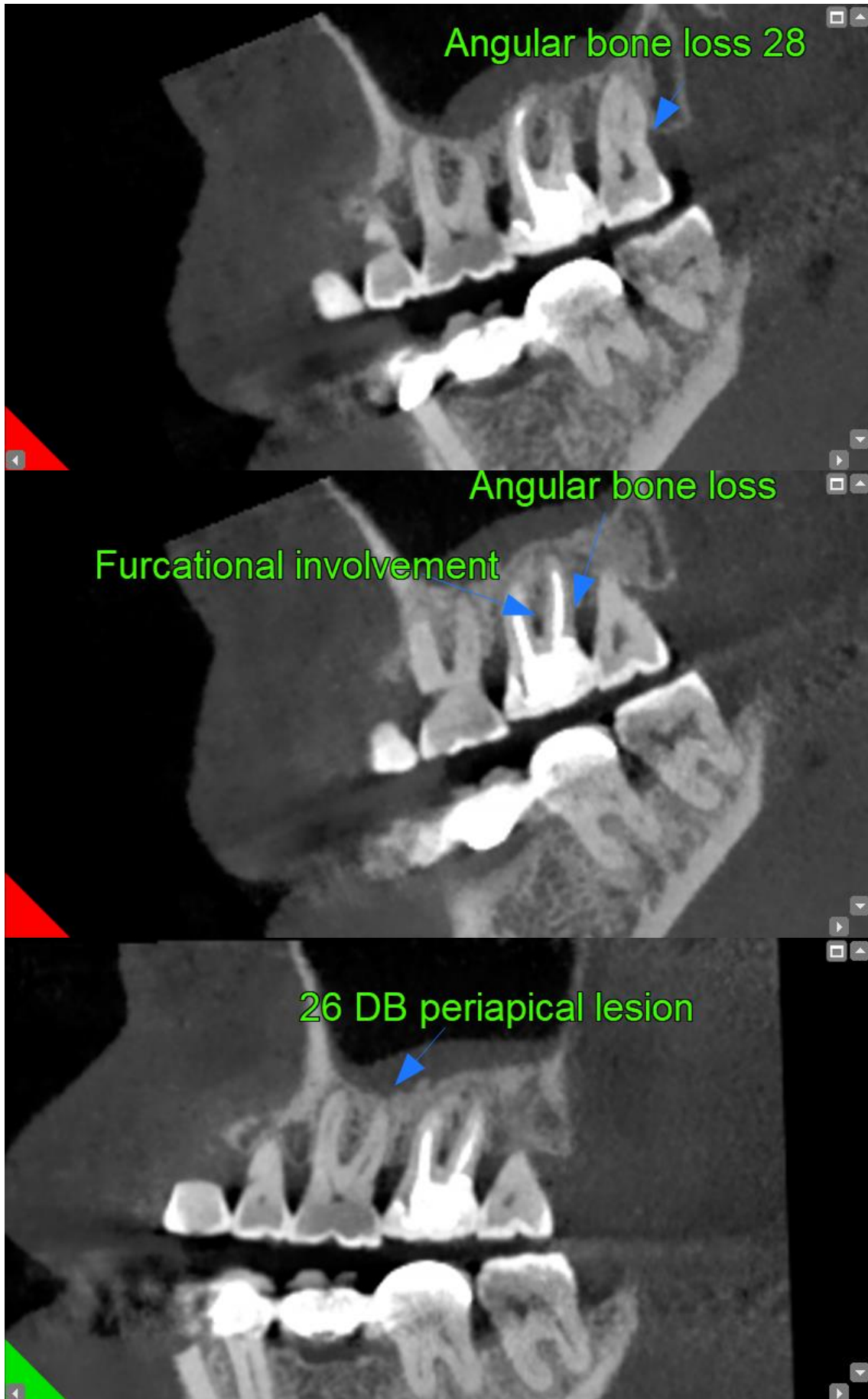

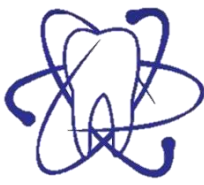

KK OPG & DENTAL X-RAYS

Opp. G. G. Hospital, Murinjapalam,
Medical College P.O. Thiruvananthapuram
Ph: +919037753718

MATHEWKUTTY PC 71/M

4-10-23



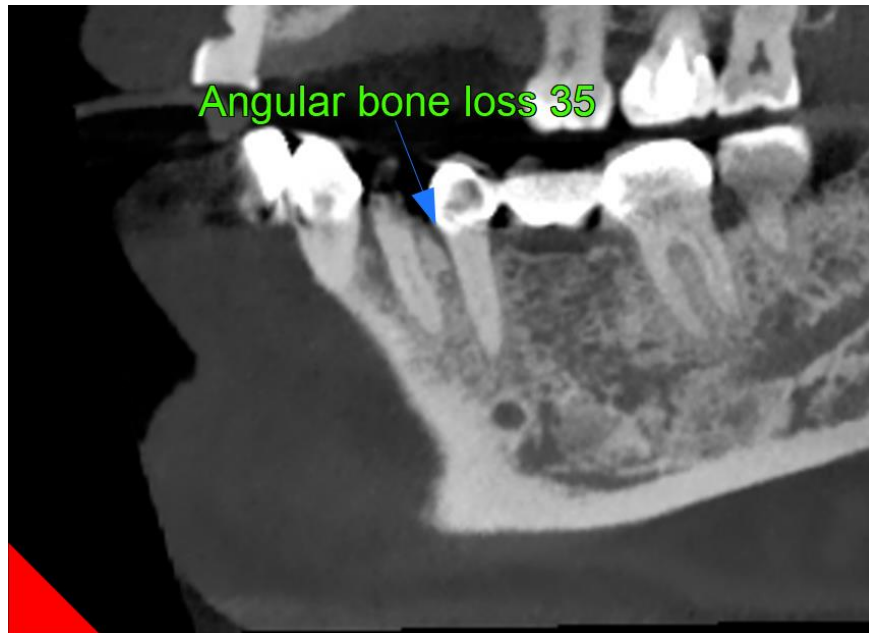

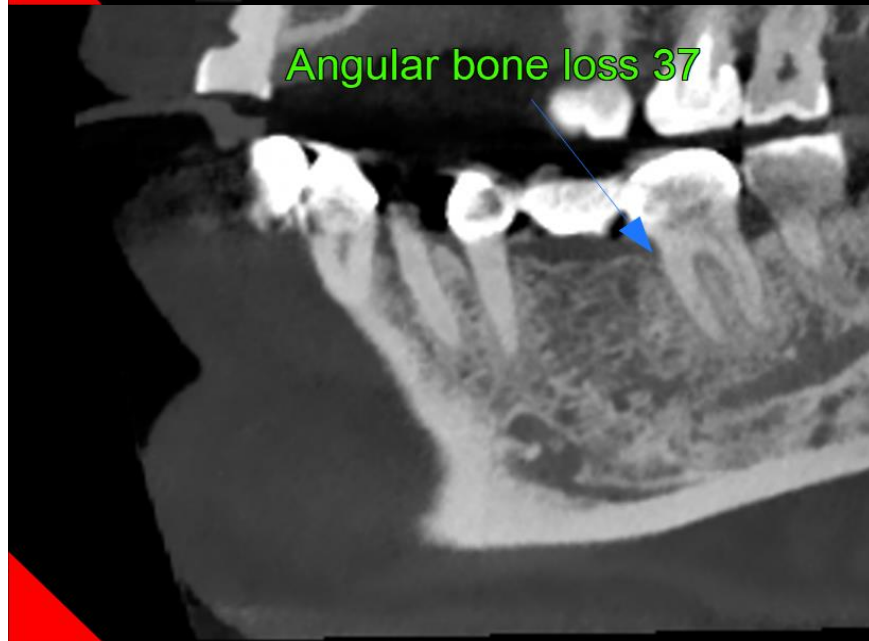

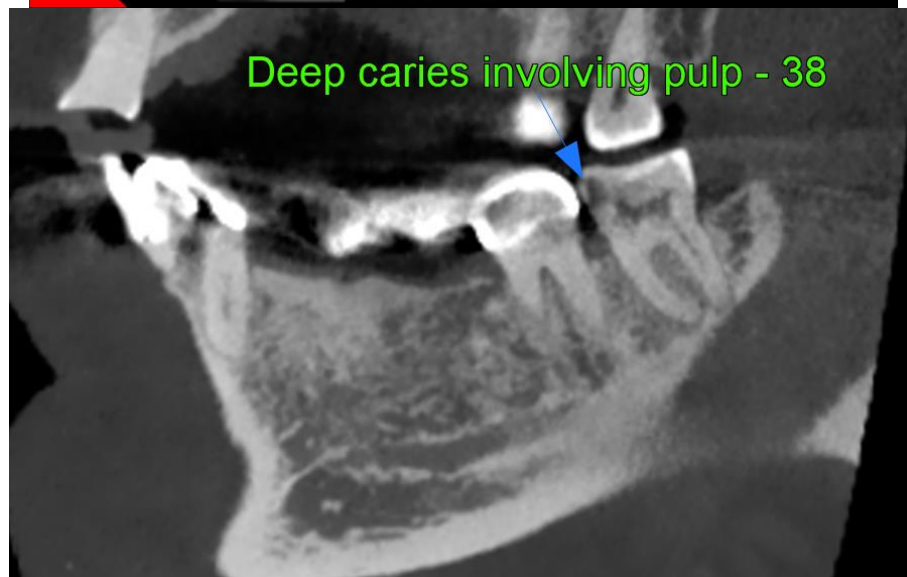

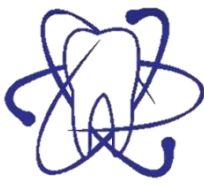

KK OPG & DENTAL X-RAYS

Opp. G. G. Hospital, Murinjapalam,
Medical College P.O. Thiruvananthapuram
Ph: +919037753718

MATHEWKUTTY PC 71/M

4-10-23





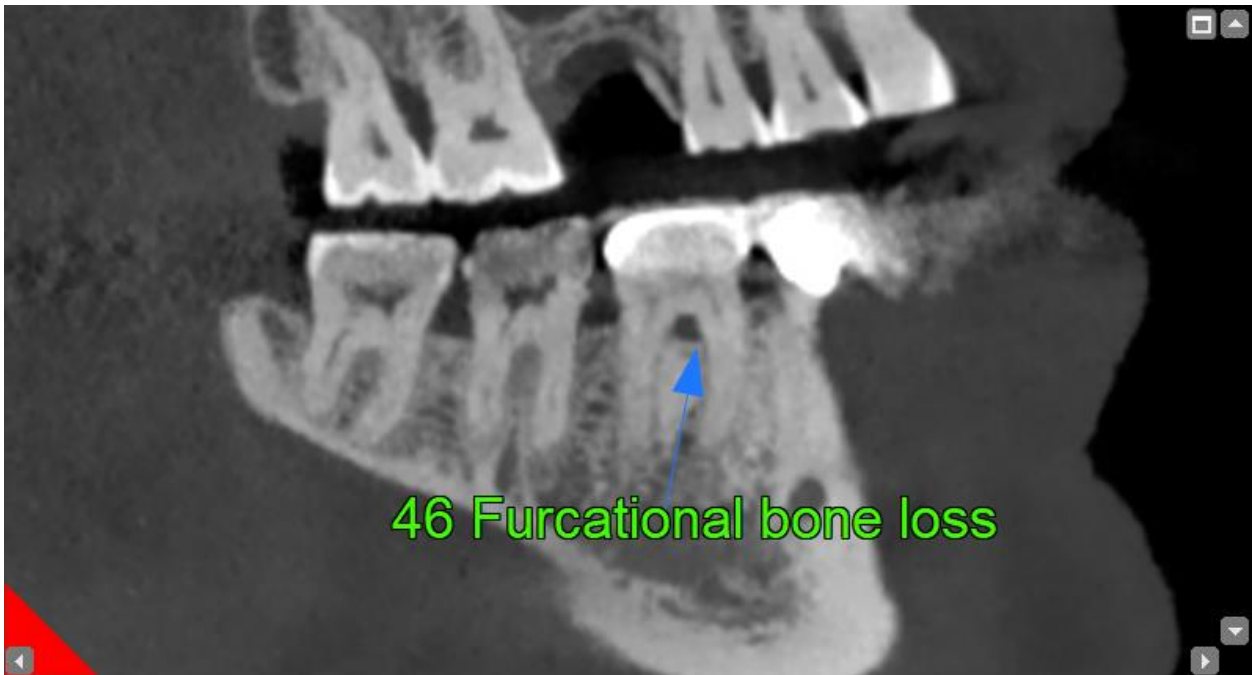

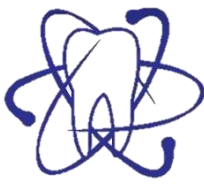

KK OPG & DENTAL X-RAYS

Opp. G. G. Hospital, Murinjapalam,
Medical College P.O. Thiruvananthapuram
Ph: +919037753718

MATHEWKUTTY PC 71/M

4-10-23

SERIAL 1MM AXIAL SECTIONS





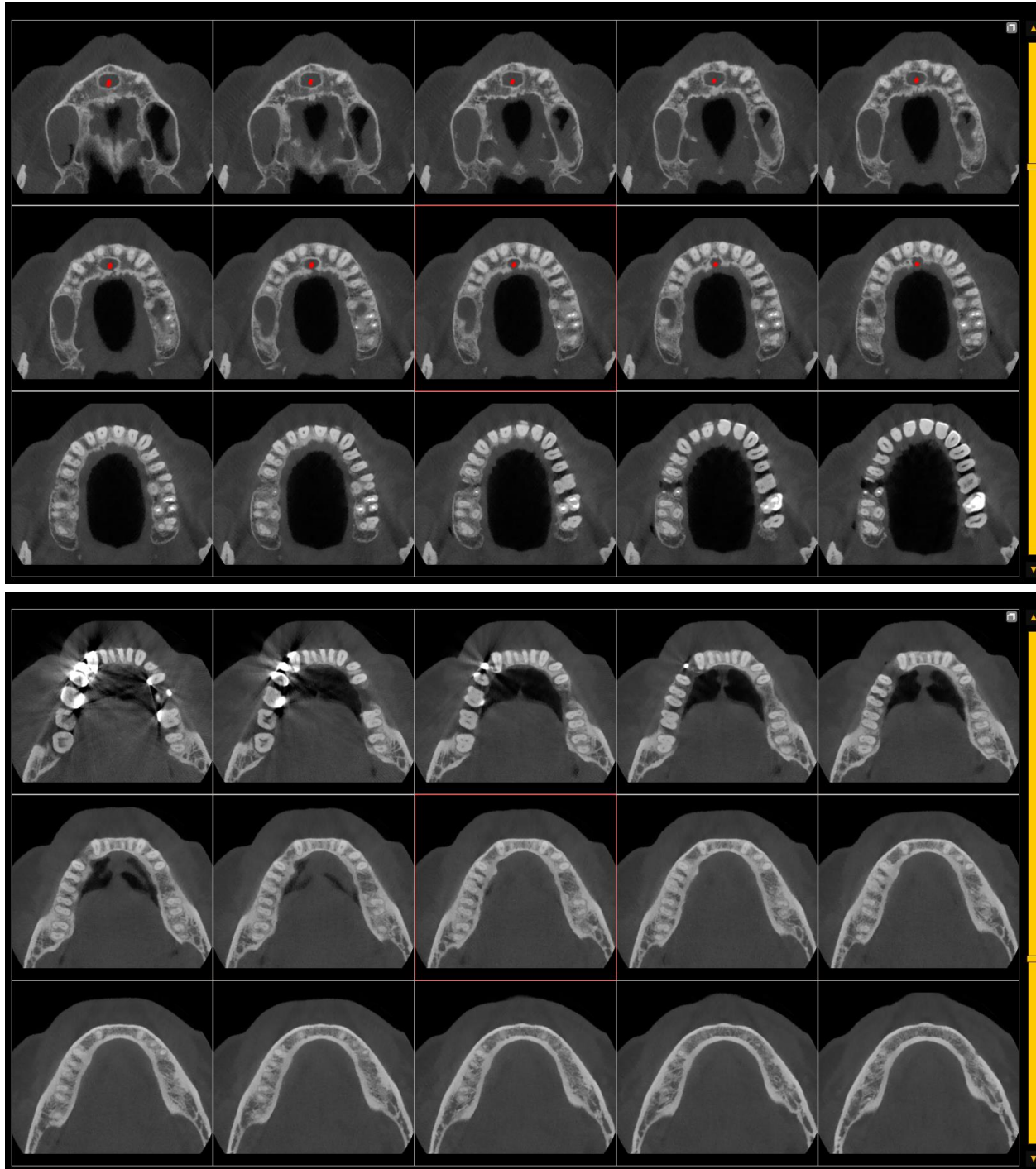

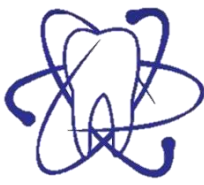

KK OPG & DENTAL X-RAYS

Opp. G. G. Hospital, Murinjapalam,
Medical College P.O. Thiruvananthapuram
Ph: +919037753718

MATHEWKUTTY PC 71/M

4-10-23

Radiographic findings/Impressions:

- **Endodontic evaluation**
 - Coronal third calcification of 12 22 root canals
 - Generalised cervical abrasion of maxillary teeth
 - Deep cervical caries extending to pulp noted irt 14 15 24 – No periapical changes
 - Deep proximal caries extending to mesial pulp horn noted irt 38 with periapical PDL widening irt distal root
 - Periapical lesion irt 26 DB root noted (trauma from occlusion?)
 - Infected RS 26
- **Periodontal status**
 - Generalised horizontal bone loss
 - Angular bone loss irt 18 28 26 27 46 37 38 35 with furcation involvement
- **Other findings**
 - Cystic expansion of nasopalatine canal noted – Nasopalatine canal cyst (usually asymptomatic, no treatment required)
 - Right and left maxillary sinus shows thickening of lining mucosa

*Inter-observer variations are expected in the metric values. Kindly correlate findings clinically. Kindly check the measurements of each site/canal in the screenshots*

Dr. Nithin Thomas, MDS

Consultant oral and maxillofacial radiologist

(MDS Oral Medicine & Radiology)

Phone Number: 9740973271